**Anterior View of Shoulder
Showing Nerves
& Vessels**

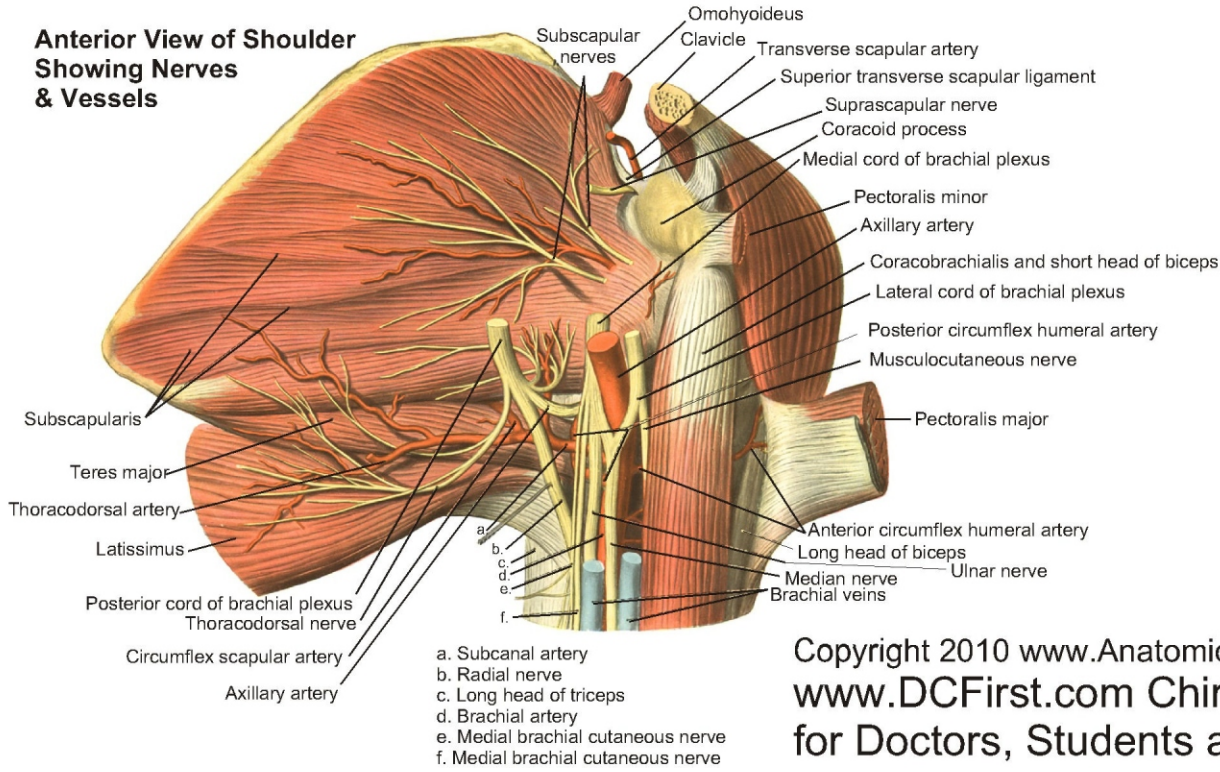

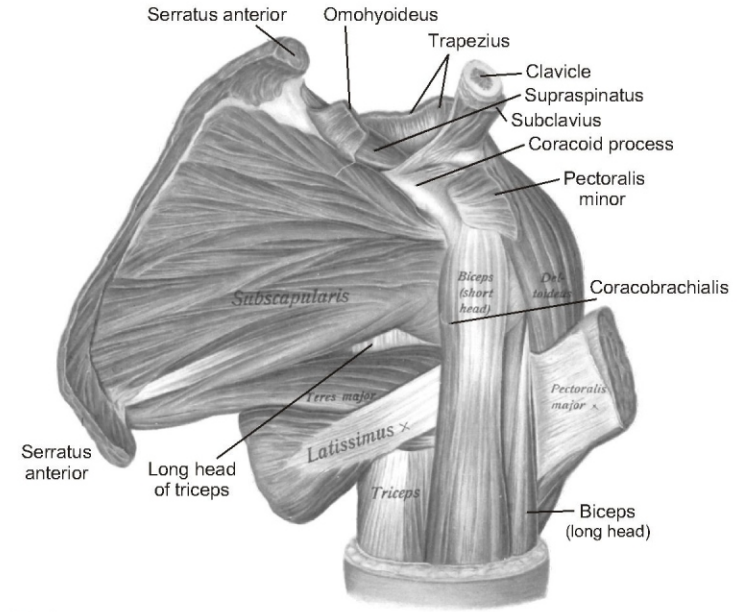

**Anterior View of
Left Scapula**

Copyright 2010 www.AnatomicalPrints.com
www.DCFirst.com Chiropractic Resources
for Doctors, Students and Patients.



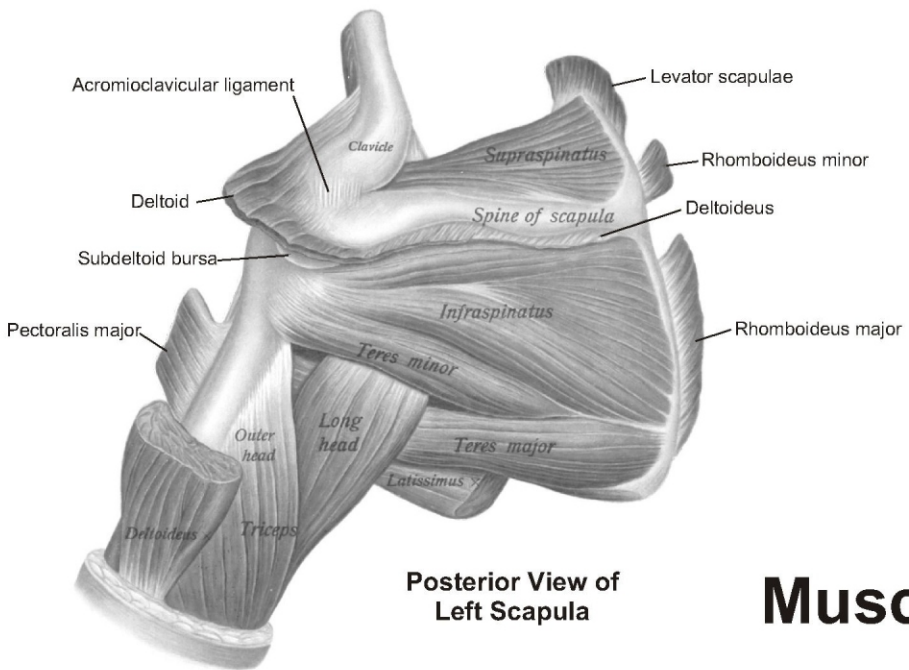

**Posterior View of
Left Scapula**



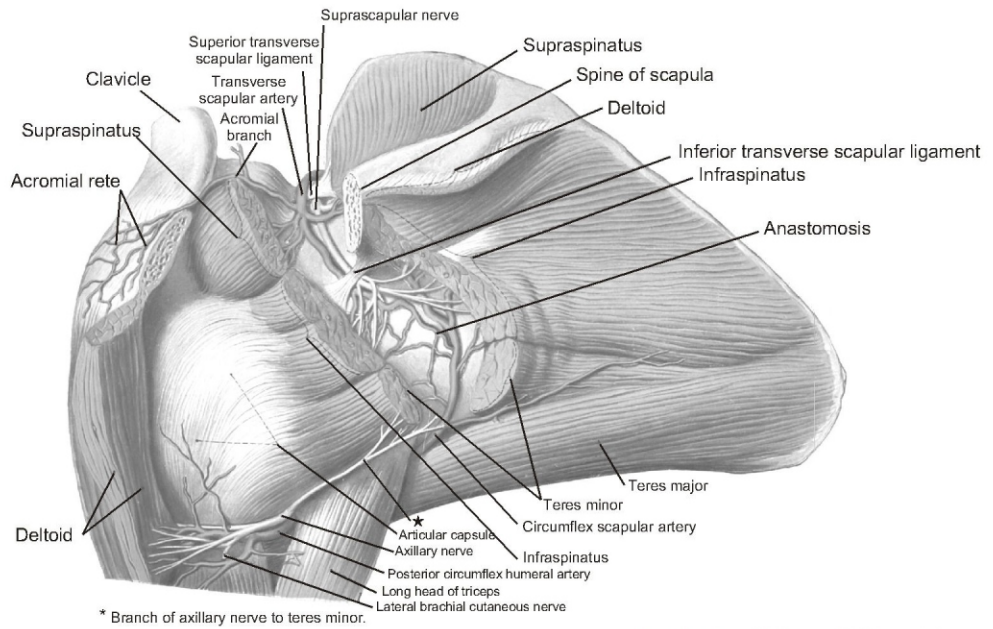

**Posterior View of Shoulder
Showing Nerves & Vessels**

Muscles of the Shoulder